

Research Journal of Pharmaceutical, Biological and Chemical Sciences

Clofazimine Therapy In Dermatology: Review.

Priyanka Kamlesh Kanoje^{1*}, Navneet Kour², Pallavi Zamre³, Ankita Mohod⁴, and Manoj Harnalikar⁵.

¹Assistant Professor, Department of Dermatology, Venereology And Leprosy, SCGMC Nanded, Maharashtra, India. ²Assistant Professor, Department of Dermatology, All India Institute Of Medical Sciences, Raipur, 492099, Chhattisgarh, India.

^{3,4} PG – First Year, Department of Dermatology, Venereology And Leprosy, SCGMC Nanded, Maharashtra, India. ⁵Head and Professor, Department of Dermatology, SRTRMC, Ambajogai, Maharashtra, India.

ABSTRACT

Clofazimine is the riminophenazine strongly liphophilic dye, has been extensively used for the treatment of leprosy but little knowledge of its mechanism of action and may be multifactorial. Due to its anti-inflammatory and antimicrobial properties, the drug has a number of dermatological indications other than leprosy such as atypical mycobacterial infections, pyoderma gangrenosum, sweet syndrome, necrobiosis lipoidica, Melkersson-Rosenthal syndrome, severe acne, pustular psoriasis, discoid lupus erythematosus, Lupus miliaris dissiminata faciae, granuloma faciale, Erythema dyschromicum perstans, morbihan disease. Clofazimine also possess antifungal property (lobomycosis). This article reviews all postulated mechanism of action, clinical experience in several skin diseases, side effect profile are summarized.

Keywords: Clofazimine, Dermatology.

https://doi.org/10.33887/rjpbcs/2023.14.4.54

*Corresponding author



INTRODUCTION

Clofazimine initially known as B663 was synthesized in 1954 by Vincent Barry and co-workers for the management of tuberculosis, however drug was proved to be ineffective. Y.T Chang and colleagues identified its effectiveness against *Mycobacterium leprae* which causes leprosy in 1955 at the National Institutes of Health (Bethesda, MD) [1]. In 1962, Browne and Hogerzeil et al first reported efficacy of clofazimine in leprosy patients in Nigeria [2]. In 1969 Novartis (Basel, Switzerland) launched it in leprosy treatment under the brand name of Lamprene. The US Food and Drug Administration approved clofazimine as an "orphan drug" in 1986 [3].

Structure

Clofazimine is a riminophenazine dye which has a phenazine nucleus with an alkylimino (Rimino) group at position 2 and phenyl substituents at positions 3 and 10. Antimicrobial activity due to alkylimino group with varying contributions according to the number and type of halogen atoms on the phenyl substituents. [4, 5].

Mechanism of action

Antimicrobial action

Redox cycling [6]

As clofazimine is highly lipophilic compound with redox potential it participates in intracellular oxidation of reduced clofazimine leading to generation of the antimicrobial reactive oxygen species (ROS) such as superoxide and H_2O_2

Membrane destabilization and dysfunction [7, 8]

Clofazimine interact with bacterial membrane phospholipid leading to generation of lysophospholipids, detergent-like agents with membrane-disruptive properties which are responsible for bactericidal effects. Lysophospholipids interfere with potassium uptake and decrease in microbial ATP production.

Figure 1: Antimicrobial action of clofazimine

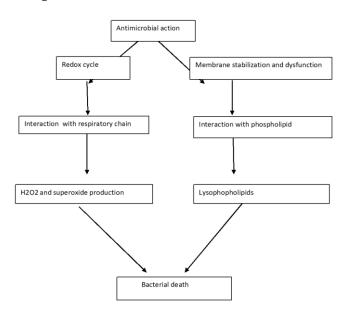

Anti-inflammatory action

• Stimulation of prostaglandin E2 synthesis and inhibition of neutrophil motility [8].



- Inhibition of T lymphocyte activation and proliferation specifically Th 1 subtype of T-helper cells [8].
- Clofazimine accumulates in macrophage, interefere with antigen processing and presentation tolympocytes and prevents interlukin 2 release [8].
- Clofazimine interfered with Ca2+ signaling in T cells activated with the potent, non-physiological stimulus phorbol myristate acetate (PMA)/ionomycin, by antagonism of the Kv 1.3 potassium channel [8, 9].
- Bind to the guanine bases of bacterial DNA, therefore block the template function of the DNA and inhibit bacterial proliferation [10].

Figure 2: Anti-inflammatory action of clofazimine

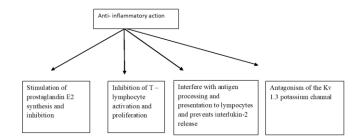

Pharmacology and pharmacokinetics

Absorption

Absorption varies from 45% to 62 % following oral administration.⁸Clofazimine has low aqueous solubility, so orally administered in coarse crystalline form has very low bioavailability with inter individual variation in absorption kinetics. To enhance bioavailability administered as a microcrystalline suspension in an oil-wax base. Intake with fatty food improves absorption to 70% [11]. The product should be protected from humidity and heat. Its shelf-life is 5 years.

Distribution

After absorption into systemic circulation, rapid distribution occurs to peripheral compartments followed by re-equilibration into the central compartments leading to low steady state plateau after several months as a consequence of its extended half-life [12]. Clofazimine is a highly liphophilic compound tend to be deposited in the gastrointestinal tract, liver, bile, gall bladder, lungs, adrenals, kidneys, lymph nodes, muscle, bone, skin and subcutaneous fat, this results in a discoloration of the organs and skin [13].

In view of its very long half-life of almost 2 months and marked tissue storage, it retains its activity even when given on a daily or alternate basis. In fact, the basis of the monthly loading dose of clofazimine 300 mg given in adults along with the pulse dose of rifampicin in the World Health Organization (WHO) standard multidrug therapy in multibacillary leprosy is based on this principle [14].

Metabolism

Partially metabolism occur in the liver by cytochrome P450 isoenzyme CYP3A4/A5and CYP1A2 resulting in interaction with drug metabolized by CYP3A4 pathway [15].

Elimination

Excretion occurs in unchanged form in urine in negligible concentration (0.0 1-0.43%) while large proportion in faeces (35%) [16]. Three metabolites are identified in the urine. Hydrolytic dehalogenation of clofazimine forms metabolite I and metabolite II are formed by a hydrolytic deamination reaction followed by glucuronidation [17]. Small amount is also eliminated in the sputum, sebum and sweat [12].

July – August 2023 RJPBCS 14(4) Page No. 440



Uses (are listed in table 1)

Table 1: MB- MDT blister pack for 12 months (adult and children)

Drug name		Adult	Children 6-14 yrs	Children less than 6 yrs
•	Dapsone	100 mg daily	50-100 mg daily	25 mg daily
•	rifamipicine	600 once a month	300-450 mg once a month	150-300 once a month
	-	(supervised dose)	(supervised dose)	(supervised dose)
•	clofazimine	300 mg once a month	150 -200 mg once a	100 mg once a month
		(supervised dose)	month	(supervised dose)
		and 50 mg daily	(supervised dose) and	and 50 mg twice a week
			50 mg alternative a day	

Table 2: Uses of clofazimine

Leprosy	Melkersson Rosenthal syndrome	Morbhian disease
Type 1 reaction	Granulomatous cheilitis	Erythema dyschromicus
Type 2 lepra reaction (ENL)	Discoid lupus erythematous	perstans
ENL not responding to steroid	Necrobiosis lipodica	Generalized pustular psoriasis
Severe ENL where use of	Pyoderma gangrenosum	Lobomycosis
corticosteroid is contraindicated	Sweet syndrome	Babesiosis
Atypical microbial infection	Lupus miliria dissiminata faciae	

Leprosy

Its accumulation within the macrophages inhibits multiplication of intracellular *M. leprae*. For the prevention of secondary dapsone resistance, clofazimine should be administered to lepromatous (LL) and borderline (BL, BB) leprosy patients in combination with dapsone and rifampicin. For the management of established dapsone resistance, clofazimine should be combined with rifampicin [12].

Recurrent type I reaction

Patients with recurrent type I reaction on face or those with persistent erythematous and edematous plaques or patches not responsive to steroids were treated with prednisolone and clofazimine who responded satisfactorily [18].

Erythema nodosum leprosum (ENL)

Anti-inflammatory properties of clofazimine in ENL patients was first observed by Browne in 1965 and this was subsequently confirmed experimentally by Vischer (19 69). Since then this additional effect of clofazimine in suppressing ENL has been confirmed by many workers, including Hastings and Trautman (1968), Imkamp (1968) and Warren (1968) [19-22].

Not responding to corticosteroids or where the risk of toxicity with corticosteroids is high [23] Start clofazimine 100 mg three times a day for maximum of 12 weeks. Taper the dose of clofazimine to100 mg twice a day for 12 weeks and then 100 mg once a day for 12–24 weeks.

Severe ENL where use of corticosteroids is contraindicated [23]

Start clofazimine 100 mg three times a day for maximum of 12 weeks. Taper the dose of clofazimine to 100 mg twice a day for 12 weeks. 100 mg once a day for 12–24 weeks.

Atypical mycobacterial infection

Clofazimine has high penetration in skin and soft tissue, so clofazimine-containing regimens plus amikacin, isepamicin, or bed aquiline are useful for management against NTM skin and soft tissue disease, like those caused by Rapidly growing mycobacteria (*M. abscessus* complex, *M. chelonae*, and *M.*

July – August 2023 RJPBCS 14(4) Page No. 441



fortuitum)and slowly growing mycobacteria (*M. avium* complex, *M. kansasii* and *M. xenopi*). clofazimine has been used in the treatment of MDR and XDR TB as a category 5 agent [24].

Melkersson-Rosenthal syndrome

Clofazimine has been demonstrated to be effective for the management of Melkersson–Rosenthal syndrome. Sussman *et al.* reported complete remission in 5/10 patients and clinical improvement in 3/10 patients with MRS treated with clofazimine [25, 26].

Granulomatous cheilitis

Beneficial effect of Combination therapy with intralesional triamcinolone and clofazimine or dapsone seen in granulomatous cheilitis [27].

Discoid lupus erythematosus

Bezerra et al conducted a randomized clinical trial in which 17 patients with CLE (12 with DLE) were treated with chloroquine (250 mg daily) and 16 patients with CLE (14 with DLE) were treated with clofazimine (100 mg daily) added to sunscreen and oral prednisone. At 6 months, 82.4% of the patients in the clofazimine group experienced complete or almost complete resolution of the skin lesions, compared with 75% in the chloroquine group [28].

Necrobiosis lipodica

Benedix F et al reported a case report of ulcerated necrobiosis lipoidica that was resistant to various treatments, then managed with clofazimine, leading to complete remission within 5 months [29].

Pyoderma gangrenosum

Michaelsson *et al.* first time used clofazimine in 8 patient for pyoderma gangrenosum in 1976 at a dose of 300–400 mg/day with remarkable effect seen with rapid healing of lesion seen in 3 to 14 days [30]. Mensinget al reported good response at 200mg in 3 of 5 cases of PG [31]. Mohan et al report a case of Superficial Variant of Pyoderma Gangrenosum with uncontrolled diabetes mellitus showed clinical response to low-dose clofazimine [32].

Sweet syndrome

Von den Driesch et al in a study of 6 patients who had previously been unsuccessfully treated with methylprednisolone for chronic and relapsing sweet syndrome. They received an clofazimine 200 mg daily for 4 weeks and then 100 mg per day for 4 more weeks resulting in almost complete remission [33].

Granuloma faciale

Bajanca R et al published a 70 year-old woman of granuloma faciale from last seven years unresponsive to multiple medical and surgical treatments. Therapy with clofazimine with oral and intralesional corticosteroids led to the regression of the facial nodules [34]. Gomez-de la Fuente et al in a case report of granuloma faciale treated with clofazimine 300 mg daily for 5 months showed remarkable clinical response [35].

Lupus miliaris dissiminata faciae

Beneficial effect of clofazimine seen in lupus miliaris disseminatus faciei (LMDF) [36].

Erythema dyschromicum perstans

Piquero-Martin et al. 1989 conducted a clinical trial with clofazimine for management of erythema dyschromicum perstans, 7 of 8 patients treated with clofazimine obtained a good-to-excellent clinical response, but all of them showed side effects such as discoloration of the skin, xerosis ,



epigastralgia [37]. Later, another study conducted by Baranda et al in 1997 reported significant improvement in 4 out of 6 patients treated, where 2 patients dropped out of the study due to intolerable side effects [38].

Morbihan disease

Solid facial edema as complication of severe acne vulgaris treated with isotretinoin monotherapy and combination therapies of isotretinoin with either ketotifen or clofazimine all produced good results in morbihan disease [39].

Generalized pustular psoriasis (von Zumbusch)

Two cases of generalized pustular psoriasis successfully treated with clofazimine [40].

Other

Lobomycosis

Clofazimine acts as membrane pertubing agent in fungi, induces a cell membrane stress response and activates Pkc1 [41, 42].

Babesiosis

Clofazimine might also an alternative chemotherapeutic agent against human babesiosis caused by B.microti [42]

Skin-pigmentary changes – dark	nausea,vomiting ,abdominal pain	Occular: -conjunctival deposition
brown pigmenatation	-3 types of enteropathy:	-crystal deposition in cornea
-Discolouration of	a.essinophilic/allergic pattern	-clofazimine crystals in tears
sweat,hair,sputum,urine and	b.Crohn's disease like pattern	
feaces	with granulomas c.clofazimine-	
Gastrointestinal	induced-crystal storing	
	histiocytosis	

Table 3: Side effects of clofazimine

Adverse effect

Skin

Pigmentary changes -clofazimine induced pigmentation is reversible but takes months to years (1-2) to clear after completion of treatment. The initial reddish to reddish-blue color due to clofazimine which is a reddish -blue aniline dye deposit inside macrophage phagolysosome. The dark brown pigmentation develops later due to ceroid lipofuscinosis. On histopathological examination stains negative for melanin and iron. Clofazimine can produce a generalized pigmentation, which is more marked on sun-exposed areas [43].

Discoloration of sweat, hair, sputum, urine, and faeces may occur. General dryness of the skin, ichthyosis, pruritus, phototoxicity, acneiform eruptions, and non-specific skin rashes have also been observed.¹²

Gastrointestinal side effect

Most common GIT side effects are nausea, vomiting, abdominal pain usually epigastric, but occasionally described as " abdominal cramps" or "colicky", intermittent loose stools, diarrhoea, anorexia, and weight loss reported in >10% of patients [12].



An early syndrome

Develops within a few days or weeks of starting clofazimine and it may be due to a direct irritant effect of the drug. This syndrome was seen in patients receiving a high dosage, especially when the drug was given in a single dose, 300 mg daily, than when it was given in divided doses, 100 mg three times a day. The symptoms subsided once the drug had been reduced or discontinued [44].

A late syndrome

After some months or years on high dosage (more than 300 mg daily), with persistent diarrhoea, loss of weight, and abdominal pain.^{12,45}

Serious side effects of clofazimine induced fatal_enteropathy [45]

3 types of enteropathies

- Eosinophilic/allergic pattern
- Crohn's disease-like pattern with granulomas
- Clofazimine-induced crystal-storing histiocytosis

Crystal enteropathy developed due to several months of high-dose clofazimine >100 mg daily because of red crystal deposition in the small bowel lamina propria.

Other GIT adverse effect

intestinal obstruction, gastrointestinal bleeding, and splenic infarction [12].

Ocular

46% of patients receiving clofazimine treatment showed conjunctival deposition, 53% display crystal deposition in the cornea and 32% of patients present with crystals in their tears [46-48].

Qt prolongation and arrhythmia

Drug interaction

Using with drugs that prolong the QT interval may cause additive QT prolongation (e.g. bedaquiline, fluoroquinolones, delamanid, azole drugs, and many others)

Contraindication

Hypersensitivity reaction

FDA category -C (Relatively contraindicated in pregnancy and lactation)

Monitoring – ECG, pregnancy, GI symptomology.

CONCLUSION

Due to its anti-inflammatory and antimicrobial properties potential for effective use in many dermatological diseases, either singly or as adjuvant therapy. The adverse effects particularly enteropathy should be given due consideration and precaution should be taken after starting the therapy.

REFERENCES

[1] Barry VC, Belton JG, Conalty ML, Denneny JM, Edward DW, O'sullivan JF, Twomey D, Winder F. A new series of phenazines (rimino-compounds) with high antituberculosis activity. Nature 1957 18;179:1013-5



- [2] Browne SG, Hogerzeil LM. "B 663" in the treatment of leprosy. Preliminary report of a pilot trial. Lepr Rev 1962; 33:6–10.
- [3] Attwood MM, Rask-Andersen M, Schiöth HB. Orphan drugs and their impact on pharmaceutical development. Trends in Pharmacological Sciences 2018;39(6):525-35.
- [4] Franzblau SG, O'Sullivan JF. Structure-activity relationships of selected phenazines against Mycobacterium leprae in vitro. Antimicrobial Agents And Chemotherapy 1988;32(10):1583-5.
- [5] Jagannath C, Reddy MV, Kailasam S, O'Sullivan JF, Gangadharam PR. Chemotherapeutic activity of clofazimine and its analogues against Mycobacterium tuberculosis. In vitro, intracellular, and in vivo studies. American Journal Of Respiratory And Critical Care Medicine 1995;151(4):1083-6.
- [6] Yano T, Kassovska-Bratinova S, Teh JS, et al. Reduction of clofazimine by mycobacterial type 2 NADH: quinone oxido-reductase: a pathway for the generation of bactericidal levels of reactive oxygen species. J Biol Chem 2011;286:10276–10287.
- [7] Oliva B, O'Neill AJ, Miller K, Stubbings W, Chopra I. Anti-staphylococcal activity and mode of action of clofazimine. Journal of Antimicrobial Chemotherapy 2004;53(3):435-40.
- [8] Cholo MC, Steel HC, Fourie PB, Germishuizen WA, Anderson R. Clofazimine: current status and future prospects. Journal of antimicrobial chemotherapy 2012;67(2):290-8.
- [9] Ren YR, Pan F, Parvez S, Fleig A, Chong CR, Xu J, Dang Y, Zhang J, Jiang H, Penner R, Liu JO. Clofazimine inhibits human Kv1. 3 potassium channel by perturbing calcium oscillation in T lymphocytes. PloS one 2008;3(12):e4009.
- [10] Morrison NE, Marley GM. Clofazimine binding studies with deoxyribonucleic acid. International journal of leprosy and other mycobacterial diseases: official organ of the International Leprosy Association 1976;44(4):475-81.
- [11] Vischer WA. The experimental properties of G 30,320 (B 663). Lepr Rev 1969; 40:1-07.
- [12] Schaad-Lanyi Z, Dieterle W, Dubois JP, Theobald W, Vischer W. Pharmacokinetics of clofazimine in healthy volunteers. Int J Lepr Other Mycobact Dis 1987;55(1):9-15.
- [13] Yawalkar SJ, Vischer W. Lamprene (clofazimine) in leprosy. Basic information. Lepr Rev 1979 ;50(2):135-44.
- [14] Levy L. Pharmacologic studies of clofazimine. The American Journal Of Tropical Medicine And Hygiene 1974;23(6):1097-109
- [15] Howlader S, Kim MJ, Jony MR, Long NP, Cho YS, Kim DH, Shin JG. Characterization of Clofazimine Metabolism in Human Liver Microsomal Incubation In Vitro. Antimicrobial Agents and Chemotherapy 2022;66(10)
- [16] Banerjee DK, Ellard GA, Gammon PT, Waters MF. 1974. Some observations on the pharmacology of clofazimine (B663). Am J Trop Med Hyg 23:1110–1115
- [17] Feng PC, Fenselau CC, Jacobson RR. Metabolism of clofazimine in leprosy patients. Drug Metabolism and Disposition 1981;9(6):521-4. PMID: 6120809.
- [18] Pai VV, Gaikwad V, Ganapati R. Facial lesions in leprosy An analysis. Int J Lepr 2002;70:120A.
- [19] Browne SG. 'B 663' Possible anti-inflammatory action in lepromatous leprosy. Lepr Rev 1965;36:9-11.[
- [20] Hastings RC, Trautman JR. B663 in lepromatous leprosy. Effect in erythema nodosum leprosum. Leprosy Review 1968;39(1):3-7
- [21] Imkamp FM. A treatment of corticosteroid-dependent lepromatous patients in persistent erythema nodosum leprosum. A clinical evaluation of G. 30320 (B663). Lepr Rev 1968;39(3):119-25
- [22] Warren AG. The use of B 663 (clofazimine) in the treatment of Chinese leprosy patients with chronic reaction. Lepr Rev 1970;41(2):74-82
- [23] World Health Organization. WHO Guidelines for the management of severe erythema nodosum leprosum (ENL) reactions. Geneva, Switzerland: World Health Organization. 2015.
- [24] Bento CM, Gomes MS, Silva T. Looking beyond Typical Treatments for Atypical Mycobacteria. Antibiotics (Basel) 2020;9(1):18
- [25] Sussman GL, Yang WH, Steinberg S. Melkersson-Rosenthal syndrome: clinical, pathologic, and therapeutic considerations. Annals of allergy 1992;69(3):187-94.
- [26] Casper J, Mohammad-Khani S, Schmidt JJ, Kielstein JT, Lenarz T, Haller H, Wagner AD. Melkersson-Rosenthal syndrome in the context of sarcoidosis: a case report. Journal of Medical Case Reports 2021;15(1):1.
- [27] Sobjanek M, Michajłowski I, Żelazny I, Mędrzycka-Dąbrowska W, Włodarkiewicz A. What is the most effective treatment of cheilitis granulomatosa in Melkersson–Rosenthal syndrome?. Journal of the European Academy of Dermatology and Venereology 2010;3(24):364-5.

July – August 2023

RJPBCS 14(4)

Page No. 445



- [28] Bezerra EL, Vilar MJ, da Trindade Neto PB, Sato EI. Double-blind, randomized, controlled clinical trial of clofazimine compared with chloroquine in patients with systemic lupus erythematosus. Arthritis Rheum 2005;52(10):3073-8.
- [29] Benedix F, Geyer A, Lichte V, Metzler G, Röcken M, Strölin A. Response of ulcerated necrobiosis lipoidica to clofazimine. Acta Derm Venereol.2009;89(6):651-2
- [30] Michaëlsson G, Molin L, Öhman S, Gip L, Lindström B, Skogh M, Trolin I. Clofazimine: a new agent for the treatment of pyoderma gangrenosum. Archives of Dermatology 1976;112(3):344-9
- [31] Mensing H. Clofazimine in dermatitis ulcerosa (pyoderma gangrenosum). Open clinical trial. Dermatologica 1988;177:232–6.
- [32] Mohan AJ, Balakrishnan S, Ambooken B, Ajithkumar K, Asokan N. Superficial Variant of Pyoderma Gangrenosum Successfully Treated with Lower Dose Clofazimine. Indian Dermatol Online J 2022;24;13(1):114-115
- [33] 33. Von Den Driesch P. Sweet's syndrome (acute febrile neutrophilic dermatosis). Journal of the American Academy of Dermatology 1994;31(4):535-56
- [34] Bajanca R, Leite L, Lobo L, Capitão-Mor M, Rodrigues JF. Granuloma faciale treatment with clofazimine 1. Journal of the European Academy of Dermatology and Venereology 1996;6(3):264-9.
- [35] Gómez-de la Fuente E, del Rio R, Rodriguez M, Guerra A, Rodriguez-Peralto JL, Iglesias L. Granuloma faciale mimicking rhinophyma: response to clofazimine. Acta Derm Venereol 2000;80(2):144.
- [36] Seukeran DC, Stables GI, Cunliffe WJ, Sheehan-Dare RA. The treatment of acne agminata with clofazimine. Br J Dermatol 1999;141(3):596-7
- [37] Piquero-Martín J, Pérez-Alfonzo R, Abrusci V, Briceño L, Gross A, Mosca W, Tapia F, Convit J. Clinical trial with clofazimine for treating erythema dyschromicum perstans. Evaluation of cell-mediated immunity. Int J Dermatol 1989;28(3):198-200.
- [38] Baranda L, Torres-Alvarez B, Cortes-Franco R, Moncada B, Portales-Perez DP, Gonzalez-Amaro R. Involvement of cell adhesion and activation molecules in the pathogenesis of erythema dyschromicum perstans (ashy dermatitis): the effect of clofazimine therapy. Archives of dermatology 1997;133(3):325-9.
- [39] Helander I, Aho HJ. Solid facial edema as a complication of acne vulgaris: treatment with isotretinoin and clofazimine. Acta dermato-venereologica. 1987;67(6):535-7.
- [40] Chuaprapaisilp T, Piamphongsant T. Treatment of pustular psoriasis with clofazimine. Br J Dermatol 1978;99(3):303-5.
- [41] Gonçalves FG, Rosa PS, de Farias Fernandes Belone A, Carneiro LB, Queiroz de Barros VL, Bispo RF, Alves da Silva Sbardelott Y, Viana Macedo Neves SA, Vittor AY, Woods WJ, Laporta GZ. Multidrug Therapy for Leprosy Can Cure Patients with Lobomycosis in Acre State, Brazil: A Proof of Therapy Study. Am J Trop Med Hyg 2020;104(2):634-639.
- [42] Tuvshintulga B, Vannier E, Tayebwa DS, Gantuya S, Sivakumar T, Guswanto A, Krause PJ, Yokoyama N, Igarashi I. Clofazimine, a Promising Drug for the Treatment of Babesia microti Infection in Severely Immunocompromised Hosts. J Infect Dis 2020;222(6):1027-1036.
- [43] Levy L, Randall HP. A study of skin pigmentation by clofazimine. International journal of leprosy and other mycobacterial diseases: official organ of the International Leprosy Association 1970;38(4):404-16.
- [44] Harvey RF, Harman RR, Black C, Read AE, Baddeley H, Davies J, Espiner HJ. Abdominal pain and malabsorption due to tissue deposition of clofazimine (Lamprene) crystals. British Journal of Dermatology 1977;97(s15):19
- [45] Singh H, Azad K, Kaur K. Clofazimine-induced enteropathy in a patient of leprosy. Indian J Pharmacol 2013;45(2):197-8.
- [46] Kaur I, Ram J, Kumar B, Kaur S, Sharma VK. Effect of clofazimine on eye in multibacillary leprosy. Indian Journal Of Leprosy 1990;62(1)
- [47] Barot RK, Viswanath V, Pattiwar MS, Torsekar RG. Crystalline deposition in the cornea and conjunctiva secondary to long-term clofazimine therapy in a leprosy patient. Indian journal of Ophthalmology 2011;59(4):328-9
- [48] Font RL, Sobol W, Matoba A. Polychromatic corneal and conjunctival crystals secondary to clofazimine therapy in a leper. Ophthalmology 1989;96(3):311.